

ABVIMS & DR. RAM MANOHAR LOHIA HOSPITAL, NEW DELHI-1
CARDIO THORACIC & VASCULAR SURGERY DEPARTMENT

Phone No.:- 011-23404609/23404480

Discharge Summary

Name : Arjun Pandey	Age/Sex: 3Yr/M	
Address: New Sunder Nagar ,Lohara,Ludhiana,Punjab,India		
CTVS No. 401/03/04/10/22		Cr. No. : 202254380
D.O.A : 06/09/22	D.O.O : 04/10/22	D.O.D. : 04/10/22
Blood Group: "B"+ve	Weight. : 11.2 Kg	

Diagnosis : CCHD/DORV/ PM-VSD/ Severe PS/ PML prolapsed/ Hypoplastic LV/ Post MAPCA coiling (22.08.2022)

Investigation: Routine blood investigations showed normal results

X-Ray

Finding:- Normal bony thorax; normal bronchovascular markings, no pleural effusion ,b/lcp angle clear

ECG: Normal sinus rhythm;

ECHO: SSLC/ RA dilated/ IAS intact/ Overriding of left AV valve < 25%/ Straddling of mitral valve present /mild-mod. MR+nt/ Mitral annulus-15.6 mm/double outlet right ventricle / small LV/ dilated RV/ Large PM VSD(inlet and non-routable)/No additional VSD/Severe PS(PG -- 70) /MPA-11mm/LPA-7mm/RPA-8.6mm/ Aorta and Rt of PA/No PDA/ No CoA/No LSVC/ NORMAL LV &RV function.

CATH(22/8/22):- DORV/ LARGE PM VSD(non routable) with sub pulmonic severe PS/ hypoplastic LV/ mild- mod. MR/ good sized PA's/ normal PA pressure/ 2 MAPCAs coiled with no residual flow in MAPCAs









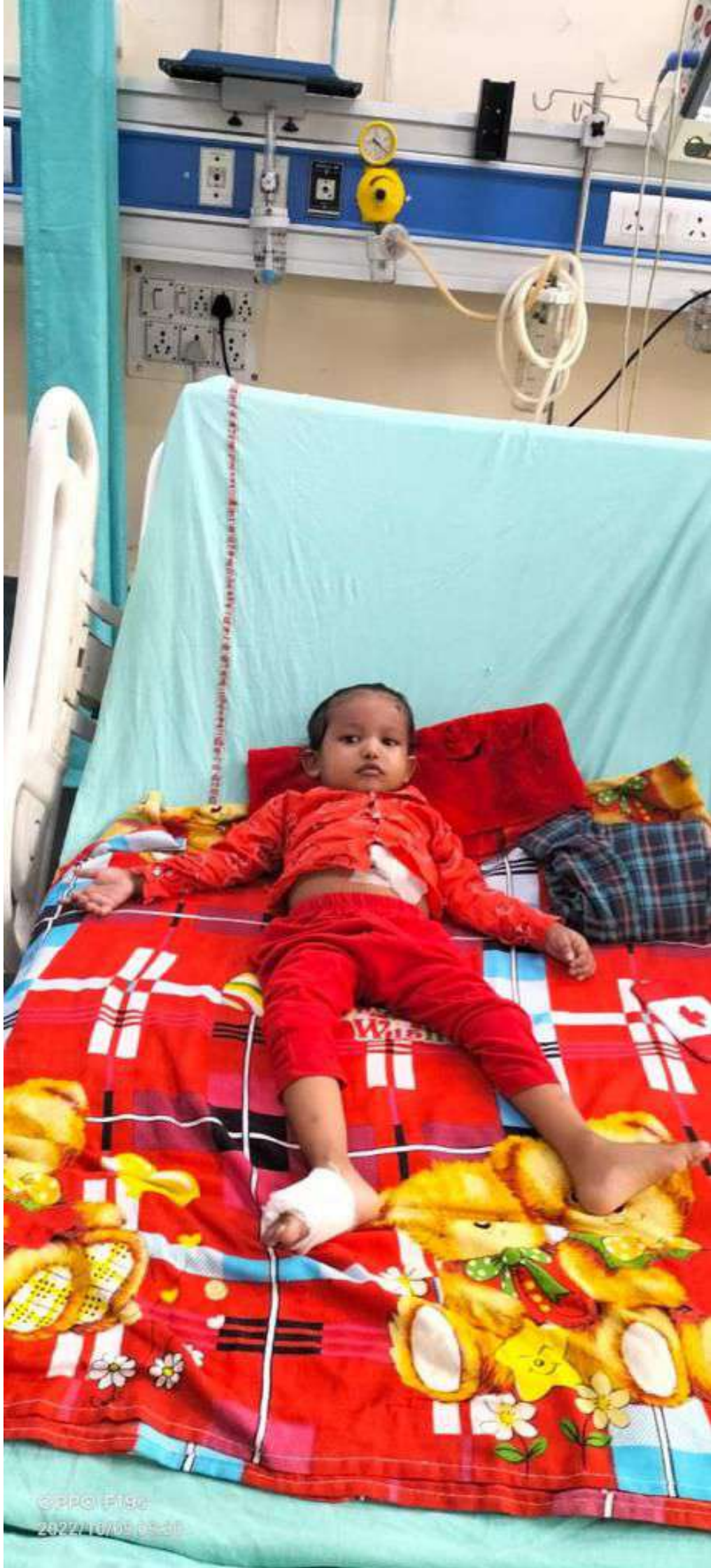

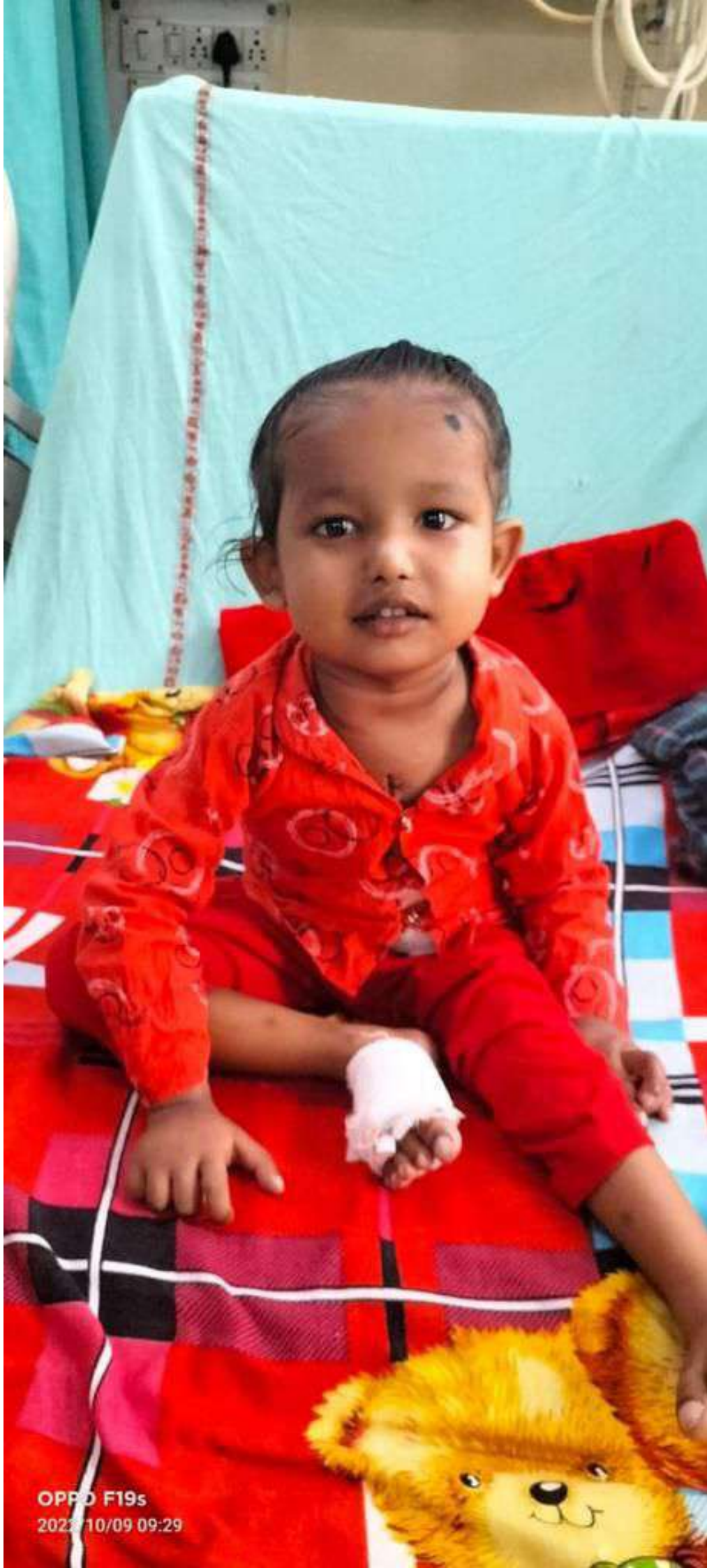

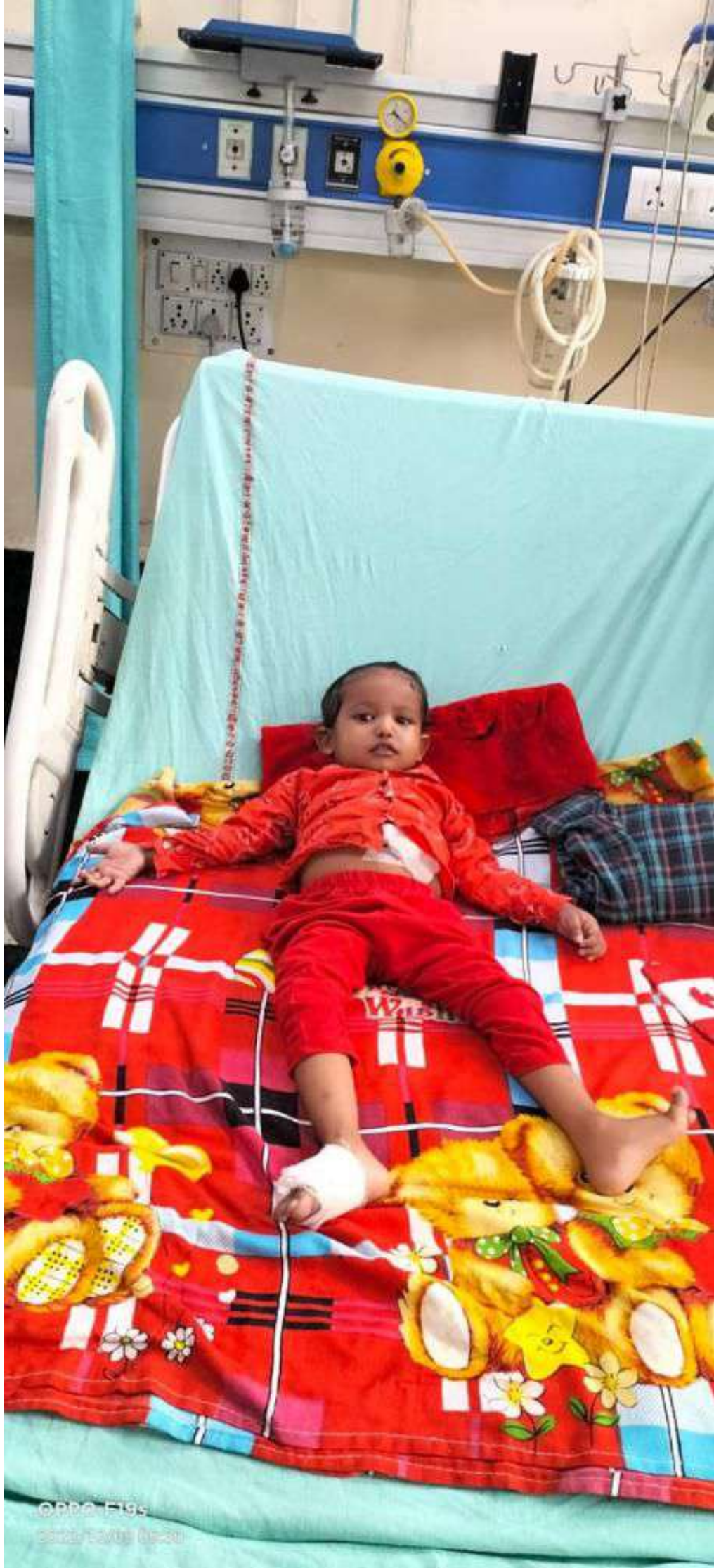

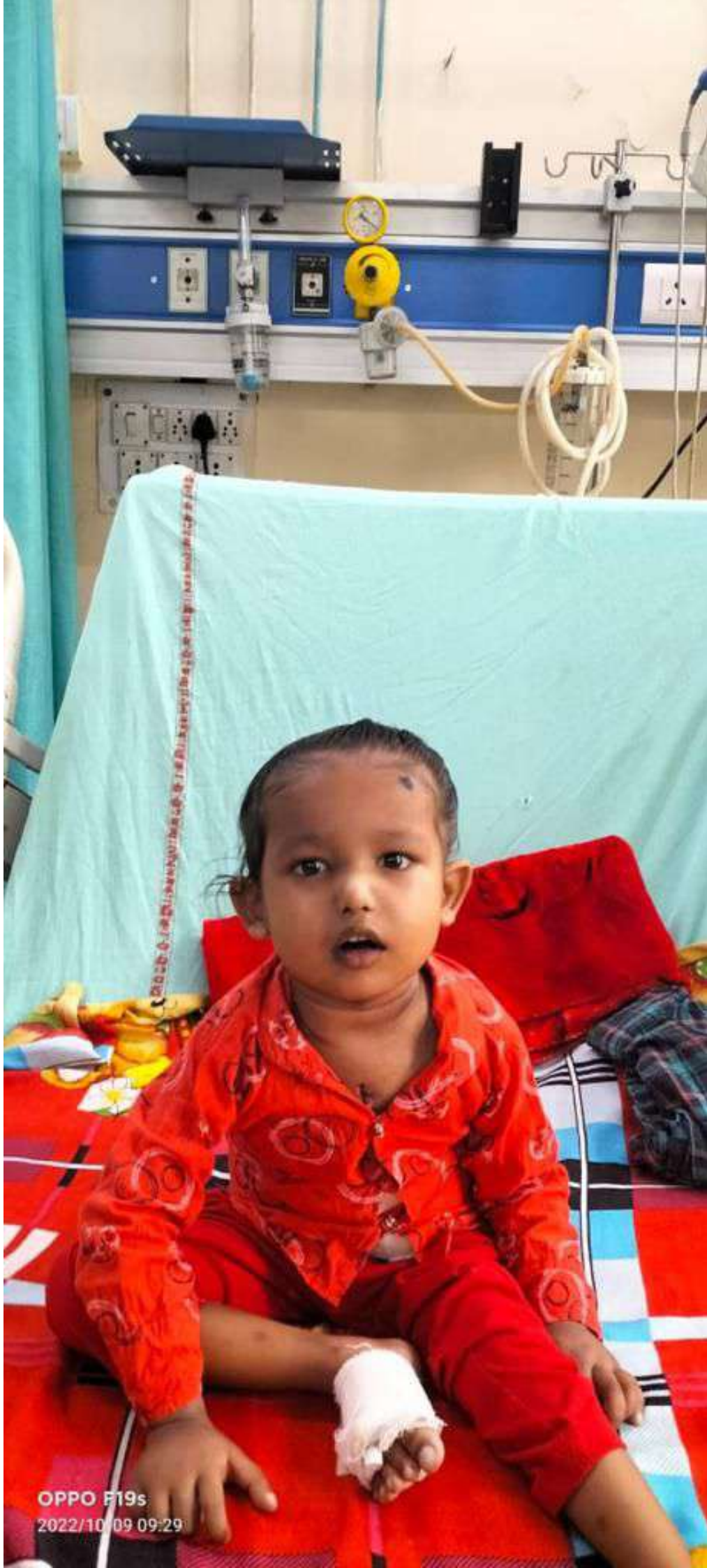

अखिल भारतीय आयुर्विज्ञान संस्थान, नई दिल्ली-110029
ALL INDIA INSTITUTE OF MEDICAL SCIENCES, NEW DELHI-110029

नाम Name	उम्र Age	लिंग Sex	वैवाहिक स्थिति Marital Status	यू.एच.आई.डी.नं. UHID No.
Anjum	2.5 yr/m			106085425
सेवा Service	वार्ड Ward	बेड Bed	व्यवसाय Occupation	धर्म Religion

ALL INJECTIONS TO BE INITIALED BY PERSON ADMINISTERING

Date & Time	Medication & Treatment	Diet	Observation by the Nurse
24/8/22	child needs admission for stabilisation & management. currently no bed in ward/HCU. Hence child is being referred to any other govt. hospital for admission (<u>RML</u> /Kalanwati).		

Mishra
SR plebs

OT NOTES

Name : Arjun Panday Age/ Sex: 3year M CR No: 202254380
Blood Group : "B" positive Wt: 11.2kg CTVS No: 401/03/04/10/22
Diagnosis : CCHD/DORV/ PM-VSD/ Severe PS/ PML prolapsed/ Hypoplastic
LV/ Post MAPCA coiling (22.08.2022)
Operation : Glenn shunt + Atrial septectomy+ MV repair
Surgeons : Prof. Dr. Palash Iyer, Dr Rahul, Dr Sridartha
Anaesthetist : Dr. Ramesh, Dr. Shovik, Dr Jaffery
Perfusionist : Mr. Jagdish, Anwar, Priya, Suuneni, Saurav
Scrub Nurse : S/N Indu, N/o Ajna
Date of Surg. : 04.10.2022

Perfusion Data: Wt.-11.2kg Ht. 91cm, BSA- 0.53 m², Pump flow 1.5 L/min.
Aortic Cannula - 14 Fr, SVC -14 Fr angled, IVC 22 Fr (st)
CPB time- 148 min ACC time- 25 min
Temperature cooled to : 33.2 C
Cardioplegia- 330ml del-nido cardioplegia given

Findings : Situs solitus, Levocardia
Innominate present
Confluent good sized pulmonary arteries
MPA ligated
Azygos vein ligated
Atrial septectomy done.
Severe MR present, repaired by Alfieri technique
Post op Glenn pressure - 10 mm Hg
B/L pleura intact

Procedure : Median sternotomy. Vertical right pericardiotomy. Patient heparinized and CPB established with aorta, innominate and IVC cannulation. MPA, RPA, both SVC and azygos vein dissected. Aorta cross clamped, cardioplegia given and heart arrested. Atrial septectomy done (approx 2cm). MR checked, severe MR found. Alfieri technique used. Acceptable moderate MR present. RA closed with 6-0 polypropylene. SVC transected at RA-SVC junction and caudal end oversewn in 2 layers with 6-0 polypropylene. RPA opened longitudinally and anastomosed to cranial end of SVC with 6-0 polypropylene in end to side fashion. Heart deaired and aortic cross clamp removed. Glenn pressure monitored by cutter line, found to be 10mmHg. Patient weaned off CPB. Heparin reversed with protamine. Serial decannulation done. Hemostasis achieved. Pericardium closed over aorta and RA. Routine chest closure with 2-0 ethibond suture after placing two mediastinal drains and Right Pleural drain. Patient shifted to ICU with stable Vitals.

Prof. Dr. Palash Iyer

Dr. Rahul

Dr. Sridartha

File No: 668/CT/21-22

Depositor Name: STEP FOR CHILD CARE TRUST SHAKARPUR DELHI

CASH RECEIPT

Phones } 26593670
26546617
26593824



Dept: 02/0140004738

ALL INDIA INSTITUTE OF MEDICAL SCIENCES
C.N. Centre, Ansari Nagar, New Delhi-110029

Receipt No.:

Received From:

OPD/ MRD No.:

ON ACCOUNT OF:

ACCOUNTS-14783/202122 (Original)CT

PATIENT ACCOUNT

MR. ADI S. PANDEY, Age: 2 Yrs 7 Mths 26 Days

0540766 (OPD)

22/10/2021

Dated:

Patient Type:

General

Room No.:



Sl No.	Service Name	Quantity	Rate	Net Amount
			16500.00	40000.00

Printed on 22/10/2021 11:52:11 AM



शरीरं पालयं सर्वं चर्मात्मकम्

Payment Mode :

INR (Rs.) :

Rs. in Words

Demand Draft DD No. :594558, Bank :Punjab National Bank, Date :20/10/2021

40000.00

Rupees Forty Six Thousand Only

MRS. PRIYA RANJAN

Please share your feedback to improve our hospital on the Website link: meraaspatal.nhp.gov.in